



Fig. 1a – bone scan, posterior static projection of the pelvis

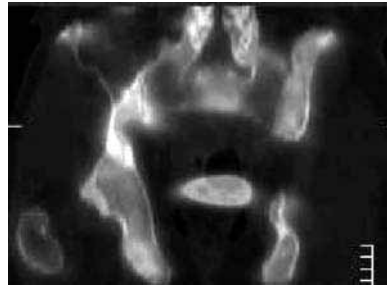

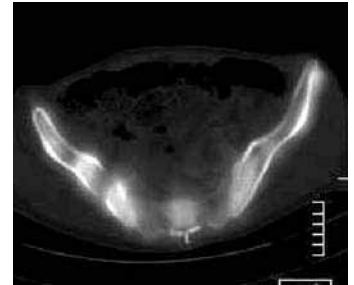

Fig. 1b,c – SPECT/CT fused images

You can see lung metastasis in the right iliac bone at the figures No. 1. Elevated osteoblastic activity rounds central osteolytic lesion displayed on the CT. (Examined December 31, 2007.)



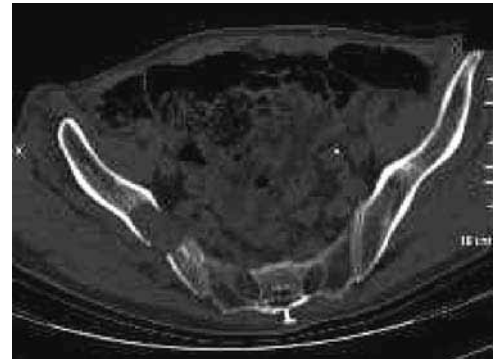

Fig. 1d – CT